



CANCER CARE TRUST

Web.add : www.cancercaretrust.org

E.id : contact@cancercaretrust.org

Contact No. : 011-65881004

PATIENT APPLICATION FORM

PATIENT'S DETAILS



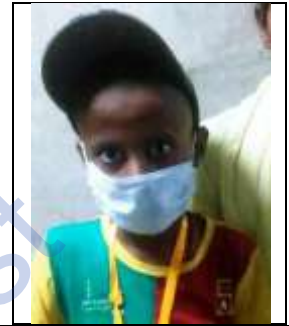

NAME:	AJAY
FATHER NAME:	MR. RAM KRIPAL
AGE:	13 YEARS
SEX:	MALE
ADDRESS:	FARIDABAD, HARIYANA
DISEASE:	TUMOR IN HIP BONE
TOTAL ESTIMATE COST:	Rs. 46,451/-
HOSPITAL / DOCTOR:	AIIMS / DR. SAMEER BAKSHI

For CANCER CARE TRUST
Gaurav
Authorised Signatory

Trustee's Signature

राम किरपाल

Parent's Signature

Performa Invoice

PREMIER SURGICAL COMPANY				GST No	07BRQPS6216J1Z6
945/1 Ground Floor, Arjun Nagar Kotla Mubarakpur, New Delhi-110003 Tel: 9560508743, 9811442020, Tel No- 01141323291, 92				Durg Lic. No	20B-101435, 21B-101436
				PAN No.	BRQPS6216J
Reverse Charge				Transport Mode	By hand
Invoice No.	GST/2018-19/PI/186	Date	22.10.2018	Vehicle No.	
Challan No.		Date		Date of Supply	
State & State Code	Delhi ,07			Place of supply	New Delhi

Details of receiver /Billed to				Detail of Consignee / Shipped to			
Name	Pt.AJAY..			Name	A.I.I.M.S		
Address	New Delhi			Address	New Delhi		
GST No.		DL.no.		GST No		DL.no.	
State & Code	DELHI. 07			State & code	DELHI 07		

S. No	Description	HSN Code no.	Lot No	Expiry date	Qty & Packing	Rate Per Unit	Amount	
<u>DEPUY SYNTHES PRODUCTS</u>								
1	4.5mm Cannulated Screw	90213100			TWO	6500/-	13000	00
2	Washer Titanium	90213100			TWO	662/-	1324	00
3	3.5mm Low Profile Plavice Plate	90213100			ONE	16895/-	16895	00
4	3.5mm Cortex Screw	90213100			TEN	1302/-	13020	00
Total							44239	00
Rs. Forty Six Thousand Four Hundred Fifty One Only.						SGST 2.5%	1106	00
						CGST 2.5%	1106	00
						IGST 5%		
						Total Sales Price	46451	00

E.&O.E
Terms & Conditions

- Interest @ 18% will be charged if bill is not paid within 30days.
- Subject to Delhi Jurisdiction

For Premier Surgical Co

[Signature]
Authorized Signatory

RADIOLOGY UNIT

Dr. B. R. Ambedkar Institute Rotary Cancer Hospital
All India Institute of Medical Sciences, New Delhi-110029

Patient Name: Mr. Ajay Unknown	Age/Gender: 12 Years and 11 Months / M
Patient UHID : 103446800	IRCH No : 208772
Accession No : 607471	Location : MO OPD
Date of Examination : 17-MAY-2018 10:22 AM	

Procedure: **CECT of Chest, Abdomen & Pelvis.**

Clinical background: C/O PNET pelvis , interim assessment

Chest

Both lungs: Normal, No focal lesion.

Mediastinum: Subcentimetric hypodense lymph nodes, few of them showing foci of calcification noted in right paratracheal, subcarinal, right hilar region

Trachea, main bronchi: Normal.

Serosal spaces: No pleural or pericardial effusion.

Abdomen & Pelvis

Liver: Normal. No focal lesion.

CBD/ Gall bladder: Normal.

Pancreas: Normal.

Spleen: Normal.

Both kidneys/ ureters: Normal, No hydronephrosis.

Retroperitoneum/ vessels: Normal. No lymph node enlargement.

Free fluid: No ascites.

Urinary bladder: Normal.

Additional information: There is sclerosis and cortical destruction of right iliac bone with a large exophytic heterogeneously enhancing soft tissue mass with multiple foci of calcification in it of LAD 10 cm in right gluteal region, infiltrating muscles and overlying skin focally and encasing superior gluteal vessels along the sciatic notch. Sciatic nerve could not be visualized separately

Bland thrombus in left common iliac vein extending into the internal iliac vein

Comparison: Compared to previous scan done outside on 19/12/2017, there is no significant interval change in the primary lesion- stable disease

Impression: Sclerosis of right iliac bone with associated large soft tissue component with extension as described

Radiologist: Dr. Priyanka (SR) / Dr. Ekta Dhamija



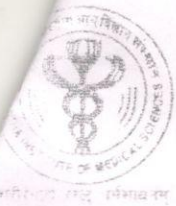

अ० भा० आ० सं० अस्पताल / AIIMS HOSPITAL
 बहिरंग रोगी विभाग / Out Patient Department
 अस्पताल के अन्दर प्रवेश मना है / SM NOT ALLOWED IN HOSPITAL PREMISES

OPR-6

यूनिट / Unit _____
 विभाग / Dept _____

व्यक्तिगत/व्यक्तिगत सं./O.P.D. Regn. No. _____

नाम/Name	पिता/पुत्र/पत्नी/पुत्री F/S/W/D of	लिंग Sex	वयु Age	पता/Addr
Ajay		M	12y	

निदान / Diagnosis **PNET (R) ilium**

दिनांक / Date	उपचार / Treatment
28/9/18	Last chemo on 26/07/18 CIDW Dr. Venkatesan <u>Advis</u> Dr. Rashan kindly help Invoice (19) Estimate for Ao Pelvis Plate - (1) + screws - (2) H. Venkatesh
	Try on 24/10/2018 Don't wait for fund coming 22/10/18 Dr. Rashan R. No: (8) Please help for early date for surgery H. Venkatesh

Cancer Care Trust